männlicher Geschlechtsapparat

Christoph Pahlitzsch

Lf 11 - Beratung

Anatomie



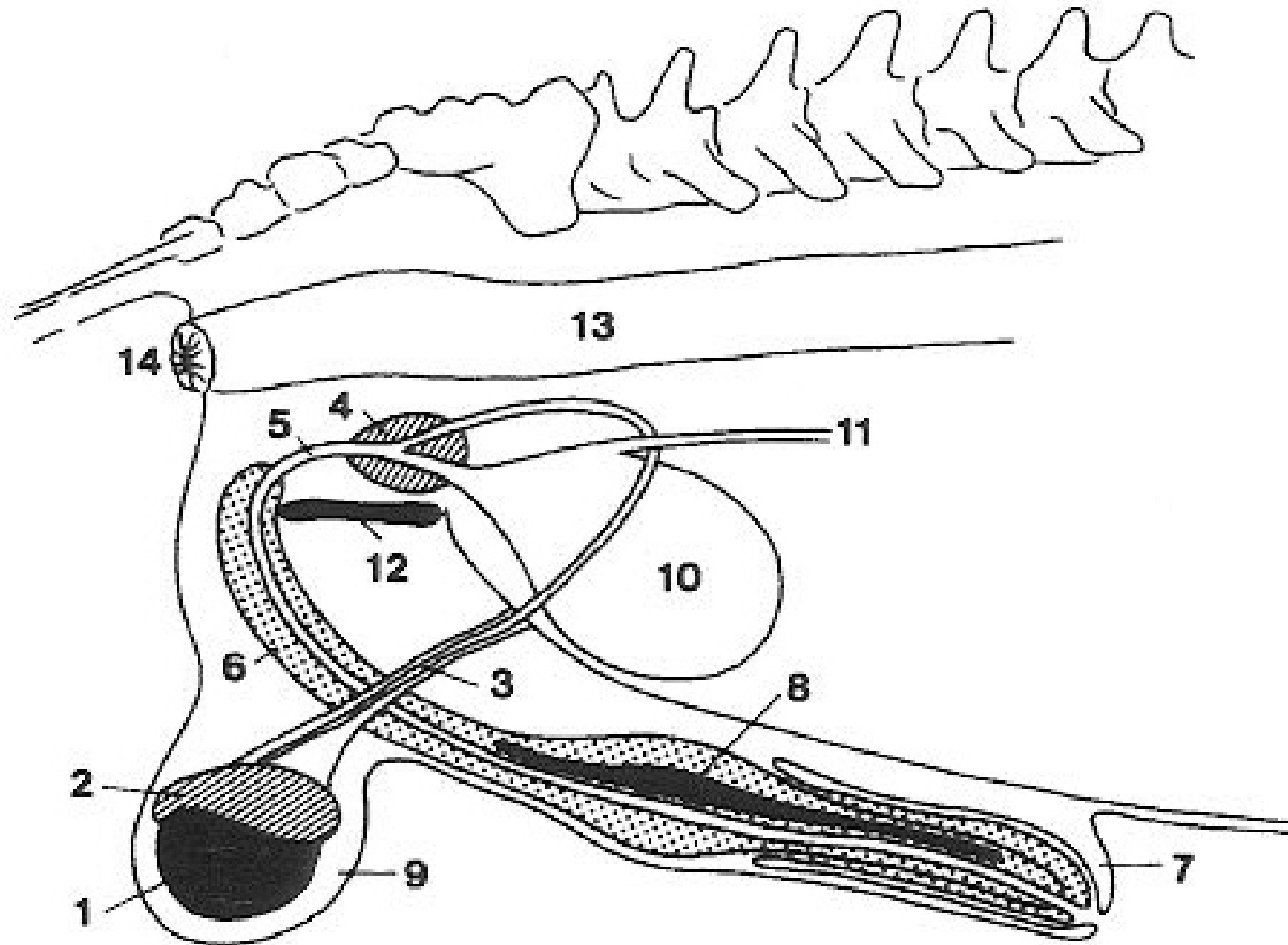

Fachausdrücke

- Hodensack
 - Samenzelle
 - Hoden
 - Nebenhoden
 - Samenleiter

 - Akzessorische Geschlechtsdrüsen
 - Vorsteherdrüse
 - Glied
 - Eichel
 - Vorhaut
- Skrotum
 - Spermium
 - Testis, Orchis
 - Epididymis
 - Vas deferens, Ductus deferens

 - - Prostata
 - Penis
 - Glans penis, Balanos
 - Präputium, Posthe

Fachausdrücke

- Orchitis
- Testosteron
 - Duratestron
- Kryptorchide
- Präputialkatarrh
- Balanoposthitis,
Balanitis

Penisformen

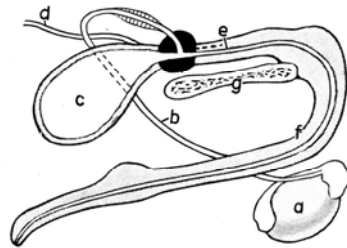

Abb. 448 (Hund)

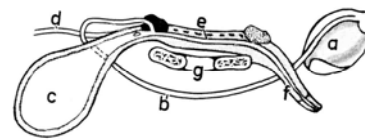

Abb. 449 (Kater)

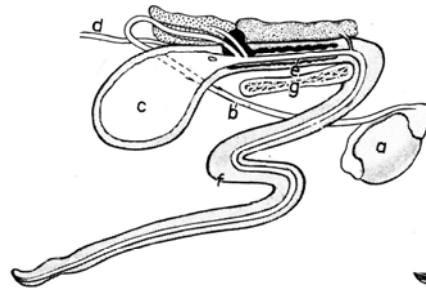

Abb. 450 (Schwein)

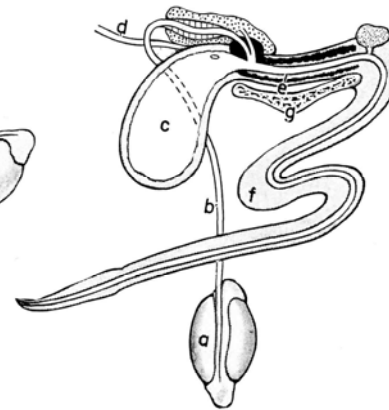

Abb. 451 (Rind)

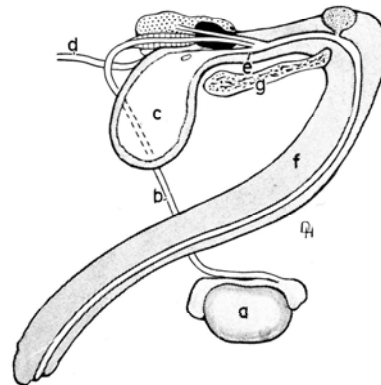

Abb. 452 (Pferd)

Penisformen und Besamung

- Scheidenbesamer
 - Bulle, Ziege, Schaf
 - (Mensch)
 - Hund
- Gebärmutterbesamer
 - Pferd
 - Schwein